



Original Research Article

Evaluation of Functional Outcome of Fluoroscopy Guided Transforaminal Epidural Steroid Injection in Lumbar Disc Herniation with Radiculopathy

Article History:

Name of Author:

Mahesh M¹, Dinakar Reddy C R²,
Nirdesh Hiremagalur Jagadeesh J³

Affiliation: ¹ MS Orthopaedics, Assistant Professor, Department of Orthopaedics, Ramaiah Medical College, Bengaluru, India.

² MS Orthopaedics, Assistant Professor, Department of Orthopaedics, Oxford Medical College, Bengaluru, India.

³ MS Orthopaedics, Consultant Orthopaedic Spine Surgeon, SPARSH Hospital, Bengaluru, India

Corresponding Author:

Mahesh M

Received: 11-11-2025

Revised: 28-11-2025

Accepted: 09-12-2025

Published: 24-12-2025

This is an open access journal, and articles are distributed under the terms of the Creative Commons Attribution-Noncommercial-Share Alike 4.0 License, which allows others to remix, tweak, and build upon the work non-commercially, as long as appropriate credit is given and the new creations are licensed under the identical terms.

Abstract: Acute lumbar disc herniation with radiculopathy is one of the most common painful disorders often disrupts work, social activities and daily living. Majority of patients improve with rest, pharmacotherapy and physical therapy. Spinal injections are also used in conjunction with medication and physiotherapy to supplement the benefits in patients with radiculopathy. Commonly used spinal injections techniques are transforaminal, caudal and inter laminar epidural steroid injection. Our study aimed to assess the functional outcome of TFESI in acute lumbar disc herniation with radiculopathy, focusing on pain relief and potential complications.

A total of 30 individuals of acute lumbar disc herniation with lower limb L5 and S1 root radiculopathy were selected and administered with TFESI under fluoroscopy control. Follow-up assessment was conducted at 1 hour post injection, 1 week, 4 weeks, 8 weeks and 12 weeks. Pain score was analysed with Visual Analog Scale score.

TFESI exhibited excellent results in early follow-ups with VAS score <3, transitioning to a moderate pain relief with VAS score of 4 at 8 weeks and VAS score of 5 by the 12-weeks post procedure. No potential complications were noted with the procedure. TFESI proves to be the effective modality of pain relief technique in patients with acute lumbar disc herniation. It is safe, easy to administer, well-tolerated, outpatient intervention and associated with fewer complications

Keywords: Lumbar disc herniation, radiculopathy, Transforaminal epidural steroid injection(TFESI), Epidural steroid injection(ESI), Methyl prednisolone, lignocaine, Fluoroscopy, VAS score.

INTRODUCTION

One of the most important causes of disability in the developed as well as the developing world is acute lumbar disc herniation with lower limb radiculopathy causing significant restrictions in activities of daily life as well as livelihood[1]. There are multiple causes for acute radiculopathy disc herniation, facet cyst, lumbar plexus pathology, SI joint pathology and conditions around sciatic nerve [2]

Of all the causes, most common cause of lumbosacral radiculopathy in all age groups is intervertebral disc prolapse and 10-15% of the patients end up eventually needing surgery due to persistent symptoms and accompanying neurological deficits[3]. Majority of patients improve with

conservative management like rest, pharmacotherapy and physical therapy. Pharmacological drugs like NSAIDs, muscle relaxants, pregabalin, gabapentin and/or nortriptyline is used in the treatment. Spinal injections also have shown promising results with regard to improvement in pain scores and early rehabilitation of the patient. Commonly used spinal injections are Transforaminal epidural steroid injections (TFESI), caudal and inter laminar injection technique. Studies by various authors report that the success rates of epidural steroid injection (ESI) is not constant and have a variable range of 20-100% (average of 67%)[4]. Usually, efficacy of ESIs on an average lasts about 3-4 months. So, the efficacy and long term effectiveness of ESIs is still controversial. ESIs can be used for treatments of radiculopathy caused by disc prolapse, axial spinal

pain and spinal canal stenosis[5]

ESIs benefit a patient by usually one of three reasons.

1. By the drug causing the space around the compressed nerve to expand,
2. Short term and immediate pain relief by the local anaesthetic.
3. Long-term anti-inflammatory effect by the steroid.

In most cases, surgery is considered to be the only treatment providing long term relief. Taking in account of the significant morbidity and mortality associated with surgery along with the cost of surgery, a series of new techniques have been considered as an

alternative, like minimally invasive lumbar decompression and per cutaneous adhesiolysis and non-surgical interventional techniques like epidural injections[6,7]. Administration of epidural injections in lumbar spine can be one of three ways-caudal epidural, lumbar inter-laminar and lumbar transforaminal[8]

. These are administered in three separate regions of the spine with variable drug delivery with variable results. Interlaminar injection requires less volume than the caudal route as entry is directed closest to the site of the pathology. Since transforaminal is target

specific, it requires a very small volume to reach the primary site of pathology specifically the dorsal root ganglion and anterolateral epidural space. Caudal entry is relatively easy and can be achieved without risk of dura puncture but requires the largest volume of around 15-40ml of drug. The mechanism of action is not comprehended very well but it is theorized that Res. J. Med. Sci., 18 (11): 381-386, 2024 the neural blockade alters the nociception pathway, of the afferent fibres reflex mechanisms, self-sustaining activity of neuron and the pattern of central neuronal activity. Combination of local anaesthetic and corticosteroids interrupt the pain spasm cycle and interrupt the nociceptor transmission as well as reduce inflammation. Atluri S. et al have performed a randomized controlled trial demonstrating that bilateral transforaminal epidural are superior to interlaminar epidural but transforaminal epidural have higher risks[9]. The aim of this study was to assess the functional outcome of TFESI in patients with acute lumbar radiculopathy, focusing on pain relief and potential complications.

MATERIAL AND METHODS

After obtaining informed and written consent, a total of 30 patients were included in this study. Patients who had acute lumbar disc herniation with unilateral radiculopathy at L5 and S1 root level, who hadn't achieved relief with oral therapies like NSAIDs,

pregabalin, gabapentin and supportive management like lumbar brace and physiotherapy for 3 weeks. All patients received TFESI as an outpatient procedure. The patients were followed up at 1 hour post procedure, 1 week, 4 weeks, 8 weeks and 12 weeks post procedure. All the patients received supportive management of NSAIDs, lumbar brace and physiotherapy.

Injection composition: a total of 5ml was injected with 2ml (80mg) methylprednisolone with 3ml of 2% lignocaine.

Case Selection:

Inclusion Criteria:

Patients with an age group of 18-60 years, either sex were selected with acute lumbar disc herniation with unilateral L5 and S1 root radiculopathy.

Exclusion Criteria:

Patients with cauda equina syndrome, patients with progressive or non-progressive neural deficits, patients with history of spinal corticosteroid injections within last one year, patients with structural spine deformities (scoliosis greater than 40°, spondylolisthesis etc.), previous low back surgery, pregnancy, diabetes mellitus, blood-coagulation disorder, allergy to local anaesthetics,

Materials:

- Injection methylprednisolone acetate 80mg.
- 2% lignocaine.
- 23-gauge, spinal needle.
- Syringes: 5ml

Methods:

After obtaining informed consent from patients, this prospective observational study was conducted at a tertiary referral health care centre in Karnataka, India, from July 2023 to December 2024.

TSESI Technique: All subjects signed a written informed consent. At first, the patient is placed in the prone position. Then fluoroscopy should be positioned perpendicular to the fracture table and the patient so that the spinus process aligned in the midline and both pedicle is in equidistance from the midline. That is called centralization. Then the fluoroscopy is tilted in cephalic or caudally to achieve squaring of the vertebra. It ensures that the anterior border and the posterior border of the vertebral body lies in the same level. After that, fluoroscopy is tilted in right or left oblique about 15-20 degrees to gain Scottie dog view of the vertebra. In Scottie dog position the pedicle forms the eye and the pars interarticularis is equivalent to the neck of the dog. The needle is entered

afterwards lateral to pars (neck of the Scottie dog) and inferior to the pedicle. The needle trajectory is maintained with the angle of the fluoroscopy (end on view). In imaging, needle should be seen as a pointed spot only. After confirming proper

positioning of the needle in all AP, lateral and contrast view, TFESI in a dose of 80 mg triamcinolone and 2ml of 2% Lignocaine is administered.

RESULTS AND DISCUSSION

A total 30 patients were enrolled for the study out of which 16 were females (53.33%) and 14 were males (46.66 %). Pain score was analysed with Visual Analog Scale score. Caudal epidural steroid injection exhibited excellent results in early follow-ups with VAS score <3, transitioning to a moderate pain relief with VAS score of 4.3 at 8 weeks and VAS score of 5 by the 12-weeks post procedure.

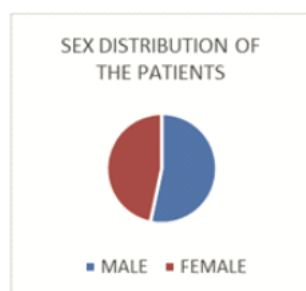

Fig. 1: Demographics

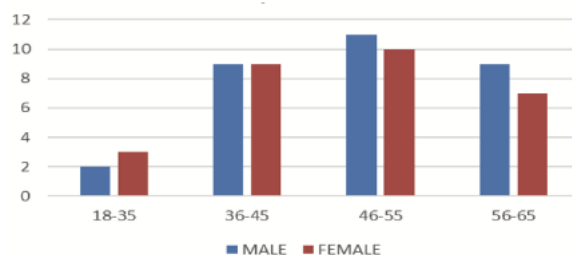

Fig. 2: Age Group from 60-80 Years with a Maximum Patient in the 46-55 Age Group Mean of 48 ± 6 Year

Table 1: Results of Pain (VAS) Score with Caudal Epidural Steroid Injection
Outcome Measure - Mean (SE) VAS Back Pain

Time (N=30)	
Pre-injection	8.1 (0.2)
1 hour post-injection	3.0(0.3)
1 week post-injection.	2.8 (0.2)
4 weeks post-injection	3.0(0.2)
8 weeks post-injection	4.3(0.2)
12 weeks post-injection	5.0 (0.2)

Redcliff et al. found that L5 involvement was prevalent in 90% of cases in their 2013 study. This suggests that, at times, the administered drug may not effectively target the pathology in caudal epidural injections[6]. Consequently, lumbar interlaminar epidural injection emerges as a more effective alternative, delivering the drug in close proximity to

the pathology. Study done by Akram et al. showed similar results of lumbar epidural of steroids injections being more effective then caudal epidural injection of steroids in treating spinal stenosis[10]. Several studies corroborate the efficacy of lumbar interlaminar epidural injection for managing lumbar spinal stenosis[11-13] . Contrary to these findings, Friedly et al.'s 2014 study contradicted the outcomes,

particularly regarding lumbar epidurals' effectiveness in treating lumbar spinal stenosis with moderate to severe leg pain[14]. Anderson criticized Friedly et al.'s study design, outcome assessment methodology, literature review quality, variability in drug injection volumes during procedures and their conclusion of inefficacy. Despite these criticisms, the results clearly indicated that both Transforaminal and Interlaminar approaches were effective, with the Inter-laminar approach demonstrating superior results[15,16]. Redcliff et al. in 2013 showed that after failure of conservative management, epidural steroid injection was the treatment of choice, despite there being conflicting randomized controlled trials regarding the efficacy and cost effectiveness. However their subgroup analysis of Spine Patient Outcomes Research Trial (SPORT) provided inaccurate conclusion because of inappropriate conclusion of literature and an improperly designed retrospective analysis and large difference in sample sizes[6]. Similarly, Bresnahan et al. and Ammendolia et al. faced criticism for inadequate search criteria and inappropriate analysis, leading to conclusions lacking evidence[16,17]. However, systematic reviews with proper methodologies have shown moderate efficacy in managing central spinal stenosis[19]. In a cohort study involving 44 patients experiencing low back and leg pain, no significant improvement was observed when compared to the administration of 40mg of methylprednisolone. Notably, these procedures were not conducted under fluoroscopy[20]. Another study reported that 23 out of 34 patients (68%) demonstrated at least a temporary or partial response to initial unscreened caudal epidural injections. Among the eight patients who received two or three epidural injections, four experienced sustained relief from their leg pain[1]. In our study, the injection of 80mg of methylprednisolone was performed under fluoroscopy, resulting in a significant improvement in pain.

The optimal method for administering epidural steroids remains a subject of debate. Among the various options, caudal epidural

injections are considered the safest and simplest, carrying minimal risks of unintended dural puncture or other adverse effects. Studies have demonstrated their significant effectiveness compared to interlaminar epidural injections[21,22]. Only 36% of interlaminar epidural injections displayed ventral contrast flow and bilateral contrast flow was observed in just 16% of cases[23]. Three years later, the same group of practitioners, who previously reported on interlaminar injection patterns, found that fluoroscopically guided caudal epidural steroid injections (ESIs) may alleviate bilateral reticular pain and enhance standing and walking tolerance in individuals with degenerative lumbar spinal stenosis[24]. While it is acknowledged that caudal

epidural injections without fluoroscopic guidance are prone to inaccuracies[25,26], studies on patients with low back pain and/or sciatica treated with caudal epidural steroid injections have indicated satisfactory effectiveness[27].

In our current study, patients underwent fluoroscopy guided TFESI based on clinical outcomes, TFESI were found to be precise and successful in all the patients. The consensus among most experts is that transforaminal epidural steroid injections (TFESI), which deliver the injectate directly to the ventral epidural space, are considered superior to caudal epidural steroid injections[22,28]. Although there are limited comparative studies between selective epidural steroid injection and caudal epidural steroid injection, a retrospective study by Lee et al. involving 233 patients with radiculopathy from spinal stenosis or herniated discs revealed that satisfaction and pain scores were higher for selective epidural steroid injection recipients compared to those who underwent caudal epidural steroid injection for up to 2 months. Interestingly, varying injectate volumes did not impact the final outcome, regardless of the administration route[29]. In a randomized evaluator-blinded study focused on subjects with S1 radiculopathy secondary to L5-S1 herniated nucleus pulposus and treated with selective epidural steroid injection, interlaminar epidural steroid injections (ILESIs), or caudal epidural steroid injection, the transforaminal route demonstrated greater effectiveness in terms of pain relief and improved function at both 12 and 24 weeks. Additionally, patients in the selective epidural steroid injection group, where ventral epidural spread was more common, experienced better outcomes[30]. One distinctive feature of caudal epidural steroid injection setting it apart from selective epidural steroid injection is that caudal epidural steroid injection attains its maximum effect at 2 weeks post-injection, while selective epidural steroid injection reaches a plateau at 6 weeks post-injection[30].

The duration of pain relief achieved through epidural steroid injections (ESI) varies and can extend up to a year[28,31]. In our study, at 12 weeks follow up, there was good pain relief. There is a potential risk of dural puncture associated with interlaminar epidural injections. Predisposing factors to dural puncture in caudal epidural steroid injections include, short stature (height less than 5feet), a short sagittal dimension of the sacrum, blind injection without fluoroscopic guidance, an inexperienced operator, the needle tip being above the level of the anterior foramen of S1 in anteroposterior view and atypical anatomy within the sacral canal, such as the presence of a tethered cord. Potential challenges in entering the caudal epidural space include, an acute angle of sacral dorsal convexity, difficulty in identifying anatomic landmarks, deformity of the sacral

coccygeal area due to previous trauma or birth defects, sealed sacra with a rare hiatus, a relatively

CONCLUSION

In our study, TFESI exhibited superior symptomatic improvement for short-term pain relief and moderate pain relief over the medium and long term. Suggesting that this interventional pain relief method could potentially serve as an alternative to spinal surgery in cases of painful radiculopathy of the lower limbs, especially if the relief is substantial. TFESI significantly reduced disability and provided improved functional outcome in patients with acute lumbar disc herniation with radiculopathy.

REFERENCES

1. 2. Nikose, S., G. Singh, P. Singh, S. Khan, D. Nikose and M. Gudhe, 2015. Comparison of interlaminar epidural steroid versus caudal steroid injection for low back pain with radiculopathy due to disc prolapse. *Int. J. Res. Med. Sci.*, 3: 3665-3671.
3. Zaina, F., C. Tomkins-Lane, E. Carragee and S. Negrini, 2016. Surgical versus non-surgical treatment for lumbar spinal stenosis. *Cochrane Database Syst. Rev.*, Vol. 2016 .10.1002 /14651858.cd010264.pub2. | ISSN: 1993-6095 | Volume 18 | Number 11 | 384 | 2024 | *Res. J. Med. Sci.*, 18 (11): 381-386, 2024
4. Bush, K., N. Cowan, D.E. Katz and P. Gishen, 1992. The Natural History of Sciatica Associated with Disc Pathology. *Spine*, 17: 1205-1212.
5. Bogduk, N., G. Brazenor, N. Christophides and et al., 1993. Epidural Steroids in the Management of Low Back Pain and Sciatica of Spinal Origin: Report of the Working Party. Sydney: National Health and Medical Research Council., 102-106.
6. Runu, R., N.K. Sinha, R. Pai, P.R. Shankar and P. Vijayabhaskar., 2005. Our experience with epidural steroid injections in management of low backpain and sciatica. *Kathmaodu University Medical Journa.*, 12: 349-354.
7. Radcliff, K., C. Kepler and A. Hilibrand., 2013. Epidural Steroid Injections Are Associated With Less Improvement in Patients With Lumbar Spinal Stenosis: a subgroup analysis of the Spine Patient Outcomes Research Trial. *Spine*, 38:279-291.
8. Laxmaiah, M. A. Salahadin, A. Sairam and B. Ramsin., 2013. An update of comprehensive evidence-based guidelines for interventional techniques in chronic spinal pain. Part II: guidance and recommendations. *Pain physician.*, 16:49-28.
9. Manchikanti, L., 1999. The role of neural blockade in the management of chronic low back pain. *Pain Digest.*, 9: 166-181.
10. Atluri, S., S.E. Glaser, R.V. Shah and G. Sudarsha., 2013. Needle Position Analysis in Cases of Paralysis From Transforaminal Epidurals: Consider Alternative Approaches to Traditional Technique. *Pain Physician*, 16: 321-334.
11. long coccyx with a "superior" location of the sacral hiatus and developmental fusion of the sacral canal.
12. Akram, M., F.M. Farooqi and S. Jabbar, 2021. Comparison of Caudal Epidural Steroid Injection with Interlaminar Lumbar Inj. Epidural in Spinal Stenosis. *Pak. J. Med. Health Sci.*, Vol. 15 .10.53350/pjmhs211581877.
13. Fairbank, J.C.T. and P.B. Pynsent, 2000. The Oswestry Disability Index. *Spine*, 25: 2940-2952.
14. Wilson-MacDonald, J., G. Burt, D. Griffin and C. Glynn, 2005. Epidural steroid injection for nerve root compression. *British Editorial Society of Bone and Joint Surgery, The J. Bone Joint Surg.. Br.* volume, 87: 352-355.
15. Koc, Z., S. Ozcakar, K. Sivrioglu, A. Gurbet and S. Kucukoglu, 2009. Effectiveness of Physical Therapy and Epidural Steroid Injections in Lumbar Spinal Stenosis. *Spine*, 34: 985-989.
16. Friedly, J.L., B.A. Comstock, J.A. Turner, P.J. Heagerty and R.A. Deyo et al., 2014. A Randomized Trial of Epidural Glucocorticoid Injections for Spinal Stenosis. *New Engl. J. Med.*, 371: 11-21.
17. Andersson, G.B.J., 2014. Epidural Glucocorticoid Injections in Patients with Lumbar Spinal Stenosis. *New Engl. J. Med.*, 371: 75-76.
18. Ammendolia, C., K. Stuber, L.K. de Bruin, A.D. Furlan and C.A. Kennedy et al., 2012. Nonoperative Treatment of Lumbar Spinal Stenosis With Neurogenic Claudication. *Spine*, 37: 609-616.
19. Bresnahan, B.W., S.D. Rundell, M.C. Dagadakis, S.D. Sullivan, J.G. Jarvik, H. Nguyen and J.L. Friedly, 2013. A Systematic Review to Assess Comparative Effectiveness Studies in Epidural Steroid Injections for Lumbar Spinal Stenosis and to Estimate Reimbursement Amounts. *PM&R*, 5: 705-714.
20. Manchikanti, L., F.J. Falco, V. Pampati and J.A. Hirsch., 2014. Lumbar Interlaminar Epidural Injections Are Superior to Caudal Epidural Injections in Managing Lumbar Central Spinal Stenosis. *Pain Physician*, 17: 691-702.
21. Manchikanti, L., S. Abdi, S. Atluri, R.M. Benyamin and M.V. Boswell, et al., 2013. An update of comprehensive evidence-based guidelines for interventional techniques in chronic spinal pain. Part II: guidance and recommendations. *Pain Physician*, 16: 249-283.
22. McGregor, A.H., N.K. Anjarwalla and T. Stambach, 2001. Does the Method of Injection Alter the Outcome of Epidural Injections *J. Spinal Disord.*, 14: 507-510.
23. Abdi, S., S. Datta and A.M. Trescot, et al., 2007. Epidural Steroids in the Management of Chronic Spinal Pain: A Systematic Review. *Pain Physician*,

10: 185-212.

22. Boswell, M.V. A.M. Trescot and S. Datta, et al., 2007. Interventional techniques: Evidence-based practice guidelines in the management of chronic spinal pain. 2007;10(1):7-111. *Pain Physician*., 10: 7-111.

23. Botwin, K.P., J. Natalicchio and A. Hanna., 2004. Fluoroscopic Guided Lumbar Interlaminar Epidural injections: A Prospective Evaluation of Epidurography Contrast Patterns and Anatomical Review of the Epidural Space. *Pain Physician*, 7:77-80.

24. Botwin, K. L.A. Brown, M. Fishman and S. Rao., 2007. Fluoroscopically guided caudal epidural steroid injections in degenerative lumbar spine stenosis. *Pain Physician*., 10: 547-558.

25. Price, C.M., P.D. Rogers, A.S. Prosser and N.K. Arden., 2000. Comparison of the caudal and lumbar approaches to the epidural space. *Ann.Rheumatic Dis.*, 59:879-882.

26. Stitz, M.Y. and H.M. Sommer, 1999. Accuracy of Blind Versus Fluoroscopically Guided Caudal Epidural Injection. *Spine*, 24: 1371-1376.

27. Sayegh, F.E., E.I. Kenanidis, K.A. Papavasiliou, M.E. Potoupnis, J.M. Kirkos and G.A. Kapetanios, 2009. Efficacy of Steroid and Nonsteroid Caudal Epidural Injections for Low Back Pain and Sciatica. *Spine*, 34: 1441-1447.